

HISTOPATHOLOGY REPORT

Patient Name	Aruna Sampath Hewavithana	Order ID	1019338
Age / Gender	45 Years / Male	Sample ID	8648468
Physician	Dr. Skandarajah	Collection Date	NA
Customer	MCC18718-Aegle Omics Private Limited	Sample Received Date	09-08-2024 07:55 PM
Report Date	16-08-2024 09:41 AM	Report Status	Final
Test Name :	Comprehensive Histopathological Review with IHC - Final Diagnosis Panel (FFPE Blocks)		

Sample Details

Lab/Biopsy No : MBH-3903-24

Clinical Details : Paravertebral mass C5 level.

Specimen Received : 1 block, 1 slide. Biopsy block.

Gross Examination : Received one paraffin block and one stained slide No XG - 13447 also received four IHC slides No XG - 13447 (CD, CD 99, CK, LCA). From Maharagama Cancer Hospital. For IHC.

Result

MICROSCOPIC DESCRIPTION

Section shows fragments of tissue showing Primitive Neuroectodermal Tumor with necrosis. Also seen are unremarkable skeletal muscle bundles.

IMMUNOHISTOCHEMISTRY:

IHC MARKERS	RESULT
PANCK	Negative
CD99	Positive
NKX2.2	Positive
Ki67	50%

IMPRESSION:

Primitive Neuroectodermal Tumor - Soft tissue, Paravertebral lesion. C5 level.

ENCLOSED: 1 block, 1 slide

Dr. Suresh Chandra
DIRECTOR HISTOPATHOLOGY
KMC REG. NO 17564

HISTOPATHOLOGY REPORT

Patient Name	Aruna Sampath Hewavithana	Order ID	1019338
Age / Gender	45 Years / Male	Sample ID	8648468
Physician	Dr. Skandarajah	Collection Date	NA
Customer	MCC18718-Aegle Omics Private Limited	Sample Received Date	09-08-2024 07:55 PM
Report Date	16-08-2024 09:41 AM	Report Status	Final
Test Name :	Comprehensive Histopathological Review with IHC - Final Diagnosis Panel (FFPE Blocks)		



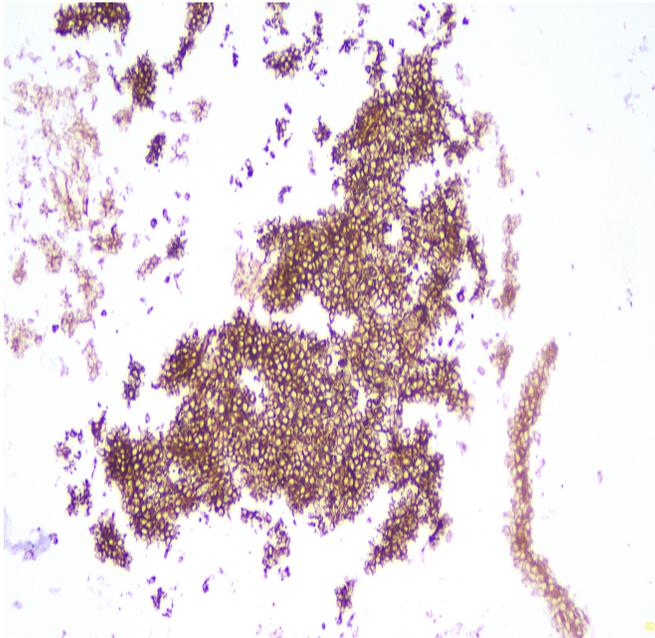

CD99



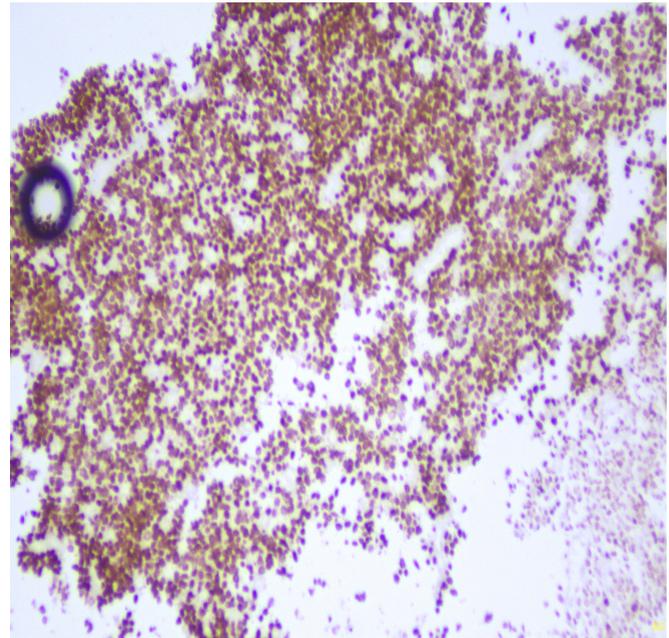

NKX 2.2

Antibodies Used:

PANCK AE1/AE3 (Dilution 1:100)

CD99 IHC099 (Ready to use)

Ki67 MIB-1 (Dilution 1:100)

NKX2.2 NX2/294 (Ready to use)

End of Report



HISTOPATHOLOGY REPORT

Patient Name	Aruna Sampath Hewavithana	Order ID	1019338
Age / Gender	45 Years / Male	Sample ID	8648468
Physician	Dr. Skandarajah	Collection Date	NA
Customer	MCC18718-Aegle Omics Private Limited	Sample Received Date	09-08-2024 07:55 PM
Report Date	16-08-2024 09:41 AM	Report Status	Final
Test Name :	Comprehensive Histopathological Review with IHC - Final Diagnosis Panel (FFPE Blocks)		

CONDITIONS OF LABORATORY TESTING AND REPORTING

Medgenome Labs Ltd, Bangalore, Karnataka, India

- All internal and external controls are satisfactory.
- This report needs to be correlated with clinical findings.
- Report has been generated on the tissue specimen submitted.
- This report is not intended for medico legal purposes.
- Report is to interpreted and used by medical personnel only.
- Delay in report generation, if any, will be communicated to the referring clinician.

