





# CONFIDENTIAL LABORATORY REPORT

Member of Clinical and Laboratory Standards Institute, U.S.A.



# ASIRI LABORATORIES

LIVE MORE  
A Seftlogic Group Company

Asiri Surgical Hospital PLC. No. 21, Kirimandala Mw, Colombo 05.  
T. +94 11 452 4448, +94 11 452 4400 F. +94 11 452 4448 E. histolab@asiri.lk

Block and slides of this specimen/s will be retained ONLY for six months after the date of this report. Specimen will be kept for one week

## HISTOPATHOLOGY

\*\* OPD/AHH/ALS \*\*

Page 1 of 1

REFERENCE No. : 01 0320 08/08/24  
 SAMPLE DATE & TIME : 08/08/2024 11:44 AGE : 76 Y/F  
 REPORT DATE & TIME : 24/08/2024 06:14 AHH2009875 / AHH8876  
 PATIENT : MRS. J.A.S. PERERA (130404447) 292C  
 REFERRED BY :

**TEST : IMMUNOHISTOCHEMICAL ASSAY OF THYROID TRANSCRIPTION FACTOR-1 (TTF-1)**

Clinical history :- History of carcinoma of ovary and left breast, CT-Multiple pulmonary metastasis.

H & E diagnosis :- L/Lung, mass lesion, USS - guided tru-cut biopsy:-  
- Non small cell carcinoma, probably adenocarcinoma solid growth pattern.

Immunohistochemistry:-

1. TTF1 - Negative
2. WT1 - Repeatedly negative in nuclei of tumour cells.  
Cytoplasmic positivity seen in some tumour cells.
3. Mammoglobin - Repeatedly done. Weak cytoplasmic positivity in tumour cells.

Conclusion :- Immunohistochemistry favours metastatic adenocarcinoma from breast. '

RP

*G.P.H. Ramani*

DR. RAMANI PUNCHIHEWA  
MBBS, D path MD, (Histopathology)  
Consultant Pathologist



# CONFIDENTIAL LABORATORY REPORT

Member of Clinical and Laboratory Standards Institute, U.S.A.



Asiri Surgical Hospital PLC. No. 21, Kirimandala Mw, Colombo 05.  
T. +94 11 452 4448, +94 11 452 4400 F. +94 11 452 4448 E. histolab@asiri.lk

## HISTOPATHOLOGY

Block and slides of this specimen/s will be retained ONLY for six months after the date of this report. Specimen will be kept for one week.

\*\* OPD/AHH/ALS \*\*

Page 1 of

REFERENCE No. : 01 0631 22/07/24  
 SAMPLE DATE & TIME : 22/07/2024 19:38 AGE : 76 Y/F  
 REPORT DATE & TIME : 04/08/2024 17:29 ASH2010906 / ALS2009112  
 PATIENT : MRS. J.A.S. PERERA 159C UHID-130404447  
 REFERRED BY : DR.MRS.LAKMALIE PARANAHEWA

### TEST : HISTOPATHOLOGY REPORT

Clinical history :- History of carcinoma of ovary and left breast, CT-Multiple pulmonary metastasis.

Specimen :- USS - guided tru-cut biopsy of mass lesion in the left lung for histology.

Macroscopy :- Received two core of pale tissue measuring 17 and 15 mm in length (2 blocks, A\*, B\*).

Microscopy :- Sections reveal cores of tumour tissue with large areas of tumour necrosis and an infiltrating carcinoma, composed of cohesive solid nodules and trabeculae lined by atypical non mucinous large epithelial cells with moderate nuclear atypia. These cells show dense irregular nuclei, inconspicuous nucleoli and scanty eccentric eosinophilic cytoplasm. Mitoses are frequent including abnormal forms. Desmoplasia is noted in the background. Normal lung, vascular emboli or perineural invasion are not seen.

Diagnosis :- L/Lung, mass lesion, USS - guided tru-cut biopsy :-  
- Non small cell carcinoma, probably adenocarcinoma solid growth pattern-see comment.

Comment :- Morphology favours metastasis. Need IHC (Mammoglobin, WT1, TTF1) to find out the primary focus breast or ovary.

RPH-3214 (S.C.T - 22/07/2024 at 10.40 am)

G.P.H. Ramani

DR. RAMANI PUNCHIHEWA  
MBBS, D path MD, (Histopathology)  
Consultant Pathologist

Dr. Ramani Punchihera  
Dear Madam  
Please arrange 100.

Department of Oncology & Radiotherapy  
Dr. P. Vijay Anand Reddy, Director

M.D., MCh, FRCR, FRCR (UK), FRCR (UK), FRCR (UK), FRCR (UK)

Dr. Prashant Upadhyay

MBBS, DNB, FRCR (UK)

Dr. K. Shilpa Reddy

MBBS, Onco Path (FRCR)



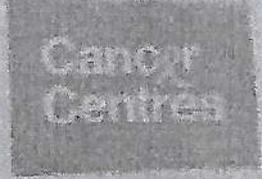

Phone: 044-41234567  
Fax: 044-41234567

Date: 13/12/24

Mrs J. Surekha Pereira  
= 64y / Female

CA @ Breast

IDC, 90%

TNBC

St = 45%

CA 115 = 3.5V

4/12/23

s/p 6x CMP [21/3/24]

s/p EBRT ~~at breast~~ [7/1/24]

↓

15/12/24 CT chest

multiple s/c pulmonary nodules

By = non-small cell ca adenoc.

PDLs awaited

Adv for further Molecular Analysis

EGFR / ROS1 / ALK / MET

s/p WGE [10/1/24]

LDH ⊕, 0/0 LDH

PT 3MI, TNBC

CT abd - s/o ovarian mass

s/p hysterectomy + BSO

⊕ ovarian tumor cells (rupture)

+PE: Negative for malignant cells

Apollon Health City Campus, Apollo Mills, Hyderabad - 500 055 India ☎ 044-41234567

☎ 044-41234567 ☎ 044-41234567 ☎ 044-41234567 ☎ 044-41234567 ☎ 044-41234567

Apollon Health City Campus, Apollo Mills, Hyderabad - 500 055 India ☎ 044-41234567

☎ 044-41234567 ☎ 044-41234567 ☎ 044-41234567 ☎ 044-41234567 ☎ 044-41234567

පාලන සෞඛ්‍ය Health	10	පාලන සෞඛ්‍ය සංවිධානය Our Parent Department	පාලන සංවිධාන OPD No.						
පුද්ගල නම Name	Mr J.A.C. Suresh Kumar								
ලිපි ලේඛ Address			වයස (වස) අවු Age (Years)		මුත්/මුත් මුත්/මුත් Sex			M	F
පිටු පිටු Referred by	පාලන සංවිධාන Government Hosp	<input type="checkbox"/>	පුද්ගල පුද්ගල Private Dispensary	<input type="checkbox"/>	පාලන සංවිධාන MOH	<input type="checkbox"/>	මුත්/මුත් මුත්/මුත් Self/Other	<input type="checkbox"/>	
පාලන සෞඛ්‍ය සහ විදිහ සහ පරීක්ෂණ Clinical History and Examination						පරීක්ෂණ පරීක්ෂණ Investigation			
						FBC	<input type="checkbox"/>		
						UFR	<input type="checkbox"/>		
						ESR	<input type="checkbox"/>		
							<input type="checkbox"/>		
							<input type="checkbox"/>		
							<input type="checkbox"/>		
පාලන පාලන Treatment						Δ CA Breast w/v lung metastasis HRR full panel + PDL1 (sp26 <sup>2</sup> )			
පිටු පිටු Referred to					පුද්ගල පුද්ගල Signature				

27<sup>th</sup> August 2024

Mrs. J.A Sunethra Perera  
Age 76Y/F  
Colombo

Dear Madam,

**QUOTATION FOR CONDUCTING GENETIC TESTING**

As requested by Dr. Sujeewa Siyambalapatiya Clinical Oncologist, we are pleased to offer you the following services for Diagnostic purpose through Strand Life Sciences, Bangalore India.

**Financial Offer**

Assess Cord	Test Name	Cost for the Toal Package (LKR)
SLS161003	HBOC Comprehensive Panel (19 Gene)	Rs. 647,250 /-
SLS810001	PDL-1 22C3 (Dako)	
SLS162000	Somatic Advantage 74 Gene Test	

- **Terms & Conditions**
- Diagnose results, reports will be given after 28 working days.
- Full payments should be transferred before the execution of the process.

**Account Details.**

Aegle Omics (Private) Limited  
Bank - Commercial Bank  
Branch- Narahenpita  
Acc No- 1000756928  
Swift Cord- CCEYLKLX

Thank you!

  
.....  
Mr. Amila Herath  
Manager Operations